

# Contents



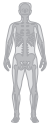

## 1 General Anatomy 1

<b>Position of the Inner Organs, Palpable Points, and Regional Lines</b> _____	2
<b>Planes and Directions of the Body</b> _____	4
<b>Osteology</b> _____	6
Skeleton of the Human Body _____	6
Bone Structure _____	8
Ossification of the Bones _____	9
<b>Arthrology</b> _____	10
Types of Joints _____	10
Architecture of the Joint _____	12
<b>Myology</b> _____	13
Shapes of Muscles _____	13
Structure of the Muscular System _____	14
<b>Comparative Imaging of Skeletal and Muscular Structures in MRI and X-Ray</b> _____	15
<b>Organization of the Circulatory System</b> _____	16
<b>Organization of the Lymphatic System</b> _____	17
<b>Organization of the Nervous System</b> _____	18



## 2 Head and Neck 19

<b>2.1 Skull</b> _____	20
<b>Bones of the Skull</b> _____	21
<b>Disarticulated Skull I</b> _____	24
Sphenoidal and Occipital Bones _____	24
Temporal Bone _____	26
Frontal Bone _____	28
<b>Calvaria</b> _____	29
<b>Base of the Skull</b> _____	30
<b>Skull of the Newborn</b> _____	35
<b>Median Sections through the Skull</b> _____	36
<b>Disarticulated Skull II</b> _____	38
Ethmoidal Bone _____	38
Ethmoidal and Palatine Bones _____	39
Palatine Bone and Maxilla _____	40
Sphenoidal, Ethmoidal, and Palatine Bones _____	43
Maxilla, Zygomatic Bone, and Bony Palate _____	45
Pterygopalatine Fossa and Orbit _____	46
Orbit, and Nasal and Lacrimal Bones _____	47
<b>Bones of the Nasal Cavity</b> _____	48
<b>Septum and Cartilages of the Nose</b> _____	49
<b>Maxilla and Mandible with Teeth</b> _____	50
<b>Deciduous and Permanent Teeth</b> _____	51
<b>Mandible and Dental Arch</b> _____	52
<b>2.2 Masticatory Apparatus and Muscles of the Head</b> _____	53
<b>Temporomandibular Joint</b> _____	54
<b>Ligaments of the Temporomandibular Joint</b> _____	55
<b>Temporomandibular Joint and Masticatory Muscles</b> _____	56
<b>Facial Muscles</b> _____	60
<b>Supra- and Infrahyoid Muscles</b> _____	62
<b>Section through the Cavities of the Head</b> _____	64
<b>Maxillary Artery</b> _____	65



## 2 Head and Neck

<b>2.3 Brain and Regions of the Head</b> _____	66	<b>Visual Apparatus</b> _____	134
<b>Brain and Cranial Nerves</b> _____	67	Orbit _____	134
Trochlear (N. IV), Facial (N. VII), Vestibulocochlear (N. VIII), Glossopharyngeal (N. IX), Vagus (N. X), Accessory (N. XI), and Hypoglossal (N. XII) Nerves _____	69	Lacrimal Apparatus and Lids _____	135
Trigeminal Nerve (N. V) _____	70	Extra-ocular Muscles _____	136
Facial Nerve (N. VII) _____	72	Layers of the Orbit _____	138
Connection with the Brain Stem _____	73	Eye Accommodation _____	140
Optic (N. II), Oculomotor (N. III), Trochlear (N. IV), Ophthalmic (N. V <sub>1</sub> ), and Abducent (N. VI) Nerves _____	74	Macula and Vessels of the Eye _____	141
Base of the Skull with Cranial Nerves _____	76	Visual Pathway and Areas _____	142
<b>Regions of the Head</b> _____	78	<b>2.5 Nasal and Oral Cavities</b> _____	145
Lateral Region _____	78	<b>Nasal Cavity</b> _____	146
Retromandibular Region _____	82	Paranasal Sinuses _____	146
Para- and Retropharyngeal Regions _____	85	Nerves and Arteries _____	148
<b>2.4 Brain and Sensory Organs</b> _____	86	<b>Sections through the Nasal and Oral Cavities</b> _____	150
<b>Scalp and Meninges</b> _____	87	<b>Oral Cavity</b> _____	152
<b>Meninges</b> _____	88	Hyoid Bone and Muscles _____	152
Dura Mater and Dural Venous Sinuses _____	88	Submandibular Triangle _____	154
Dura Mater _____	90	Salivary Glands _____	155
Pia Mater and Arachnoid _____	91	<b>2.6 Neck and Organs of the Neck</b> _____	156
<b>Brain</b> _____	92	<b>Median Sections through the Head and Neck</b> _____	157
Median Sections _____	92	<b>Muscles of the Neck</b> _____	158
Arteries and Veins _____	94	<b>Larynx</b> _____	160
Arteries _____	95	Cartilages and Hyoid Bone _____	160
Arteries and the Arterial Circle of Willis _____	100	Muscles _____	162
Cerebrum _____	101	Vocal Folds _____	163
Cerebellum _____	104	Nerves _____	164
Dissections _____	106	<b>Larynx and Oral Cavity</b> _____	165
Limbic System _____	109	<b>Pharynx</b> _____	166
Hypothalamus _____	110	Muscles _____	168
Subcortical Nuclei _____	111	<b>Vessels of the Head and Neck</b> _____	170
Ventricular System _____	114	Arteries _____	170
Brain Stem _____	116	Arteries and Veins _____	172
Coronal and Cross Sections _____	118	Veins _____	173
Horizontal Sections _____	120	Lymph Vessels and Nodes _____	174
<b>Auditory and Vestibular Apparatus</b> _____	124	<b>Regions of the Neck</b> _____	176
Temporal Bone _____	127	Anterior Region _____	176
Middle Ear _____	128	Lateral Region _____	180
Auditory Ossicles _____	130		
Internal Ear _____	131		
Auditory Pathway and Areas _____	133		



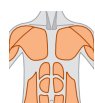

### 3 Trunk

189

<b>Skeleton</b> _____	190
<b>Head and Vertebral Column</b> _____	193
Joints Connecting to the Head _____	194
Cervical Vertebral Column _____	196
<b>Vertebrae</b> _____	198
Vertebral Joints _____	200
<b>Thorax and Vertebral Column</b> _____	201
Costovertebral Joints and Intercostal Muscles _____	204
Costovertebral Joints _____	205
<b>Ligaments of the Vertebral Column</b> _____	206
<b>Surface Anatomy of the Anterior Body</b> _____	208
Female _____	208
Male _____	209
<b>Thoracic Wall</b> _____	210
<b>Thoracic and Abdominal Walls</b> _____	212
Vessels and Nerves _____	218
<b>Inguinal Region</b> _____	221
Male _____	221
Female _____	224
<b>Surface Anatomy of the Back</b> _____	225
<b>Back</b> _____	226
Muscles _____	226
Nerves _____	230
<b>Spinal Cord</b> _____	234
Intercostal Nerves _____	236
Lumbar Plexus _____	237
<b>Lumbar Part of the Vertebral Column and Spinal Cord</b> _____	238
<b>Vertebral Canal and Spinal Cord</b> _____	240
Median Sections _____	241
<b>Nuchal Region</b> _____	242



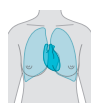

### 4 Thoracic Organs

251

<b>Position of the Thoracic Organs</b> _____	252
<b>Respiratory System</b> _____	254
Bronchial Tree _____	254
Projections of Lungs and Pleura _____	256
Lungs _____	257
Bronchopulmonary Segments _____	258
<b>Heart</b> _____	260
Position of Heart and Related Vessels _____	260
Isolated Heart _____	262
Function _____	264
Valves _____	266
Direction of Blood Flow _____	268
Conducting System _____	269
Coronary Arteries _____	270
Fetal Circulatory System _____	272
<b>Regional Anatomy of the Thoracic Organs</b> _____	274
Internal Thoracic Vein and Artery _____	274
Anterior Mediastinum and Pleura _____	275
Thymus _____	276
Heart _____	278
Pericardium _____	282
Pericardium and Epicardium _____	283
<b>Posterior Mediastinum</b> _____	284
Mediastinal Organs _____	284
<b>Diaphragm</b> _____	292
<b>Coronal Sections through the Thorax</b> _____	294
<b>Horizontal Sections through the Thorax</b> _____	296
<b>Mammary Gland</b> _____	298



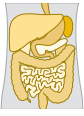

## 5 Abdominal Organs

299

<b>Position of the Abdominal Organs</b> _____	300
<b>Anterior Abdominal Wall</b> _____	301
<b>Stomach</b> _____	302
<b>Pancreas and Bile Ducts</b> _____	304
<b>Liver</b> _____	307
<b>Spleen</b> _____	309
<b>Vessels of the Abdominal Organs</b> _____	310
Vessels of Upper Abdominal Organs and Small Intestine _____	310
Portal Circulation _____	313
Mesenteric Artery and Vein _____	314
Vessels of Retroperitoneal Organs _____	315
<b>Dissection of the Abdominal Organs</b> _____	316
Colon, Cecum, and Vermiform Appendix _____	317
Mesentery, Duodenojejunal Flexure, and Ileocecal Valve _____	318
Upper Abdominal Organs _____	319
Lower Abdominal Organs _____	324
<b>Posterior Abdominal Wall</b> _____	326
Pancreas and Bile Ducts _____	326
Pancreas, Bile Ducts, Spleen, and Liver _____	327
Root of the Mesentery and Peritoneal Recesses _____	328
<b>Horizontal Sections through the Abdominal Cavity</b> _____	330
<b>Midsagittal Sections through the Abdominal Cavity</b> _____	332



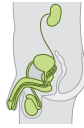

## 6 Retroperitoneal Organs

333

<b>Position of the Urinary Organs</b> _____	334
<b>Kidney</b> _____	336
Arteries _____	338
Arteries and Veins _____	339
<b>Retroperitoneal Region</b> _____	340
Urinary System _____	340
Lymph Vessels and Nodes _____	342
Arteries _____	344
Vessels and Nerves _____	345
Autonomic Nervous System _____	346
<b>Male Urogenital System</b> _____	348
<b>Male Genital Organs (isolated)</b> _____	350
<b>Male External Genital Organs</b> _____	352
Penis _____	354
<b>Male Internal Genital Organs</b> _____	355
Testis and Epididymis _____	355
Accessory Glands _____	356
<b>Pelvic Cavity in the Male</b> _____	357
Coronal Sections _____	357
Vessels of the Pelvic Organs _____	358
Vessels and Nerves of the Pelvic Organs _____	361
<b>Urogenital and Anal Regions in the Male</b> _____	362
<b>Female Urogenital System</b> _____	366
<b>Female Genital Organs (isolated)</b> _____	368
<b>Female Internal Genital Organs</b> _____	370
Uterus and Related Organs _____	371
Arteries and Lymph Vessels _____	372
<b>Female External Genital Organs</b> _____	373
<b>Inguinal Region and Female External Genital Organs</b> _____	374
<b>Urogenital and Anal Regions in the Female</b> _____	375
<b>Pelvic Cavity in the Female</b> _____	378
Coronal and Horizontal Sections _____	378



**7 Upper Limb** 380

<b>Skeleton of the Shoulder Girdle and Thorax</b>	381
Scapula and Clavicle	383
<b>Skeleton of the Shoulder Girdle and Humerus</b>	384
Humerus	385
<b>Skeleton of the Forearm</b>	386
<b>Skeleton of the Forearm and Hand</b>	387
<b>Skeleton of the Hand</b>	388
<b>Joints and Ligaments of the Shoulder</b>	390
<b>Joints and Ligaments of the Elbow</b>	391
<b>Ligaments of the Hand and Wrist</b>	392
<b>Muscles of the Shoulder and Arm</b>	394
Dorsal Muscles	394
Pectoral Muscles	396
<b>Muscles of the Arm</b>	398
<b>Muscles of the Forearm and Hand</b>	400
Flexor Muscles	400
Extensor Muscles	404
<b>Muscles of the Hand</b>	406
<b>Arteries</b>	408
<b>Veins</b>	410
<b>Nerves</b>	411
<b>Surface Anatomy of the Upper Limb</b>	413
Posterior and Lateral Aspects	413
Anterior Aspect	414
<b>Neck and Shoulder</b>	415
<b>Shoulder</b>	416
Posterior Region	416
Anterior Region	418
<b>Shoulder and Arm</b>	420
<b>Axillary Region</b>	422
<b>Brachial Plexus</b>	425
<b>Arm</b>	426
<b>Cubital Region</b>	428
<b>Forearm and Hand</b>	432
Posterior Region	432
Anterior Region	434
<b>Hand</b>	436
Posterior Region	436
Anterior Region	440
<b>Sections through the Upper Limb</b>	444



**8 Lower Limb** 446

<b>Skeleton of the Pelvic Girdle and Lower Limb</b>	447
<b>Skeleton of the Pelvis</b>	448
<b>Bones of the Pelvis</b>	452
<b>Bones of the Hip Joint</b>	454
<b>Femur</b>	455
<b>Skeleton of the Leg</b>	456
<b>Bones of the Knee Joint</b>	457
<b>Skeleton of the Foot</b>	458
<b>Ligaments of the Pelvis and Hip Joint</b>	460
<b>Knee Joint</b>	462
<b>Ligaments of the Knee Joint</b>	463
<b>Joints of the Ankle</b>	465
<b>Ligaments of the Foot</b>	466
<b>Muscles of the Thigh</b>	468
Adductor Muscles	468
Gluteal Muscles	470
Flexor Muscles	471
<b>Muscles of the Leg</b>	473
Flexor Muscles	473
<b>Muscles of the Leg and Foot</b>	474
Deep Flexor Muscles	476
Extensor Muscles	478
<b>Muscles of the Foot</b>	479
<b>Arteries</b>	482
<b>Veins</b>	484
<b>Nerves</b>	486
Lumbosacral Plexus	487
<b>Surface Anatomy of the Lower Limb</b>	488
Posterior Aspect	488
Anterior Aspect	489
<b>Thigh</b>	490
Anterior Region	490
<b>Gluteal Region</b>	494
<b>Thigh</b>	496
Posterior Region	496
<b>Knee and Popliteal Fossa</b>	498
<b>Crural Region</b>	501
<b>Crural Region and Foot</b>	504
<b>Foot</b>	507
Posterior Region	507
Anterior Region	510
<b>Sections through the Lower Limb</b>	514

**Index** 517